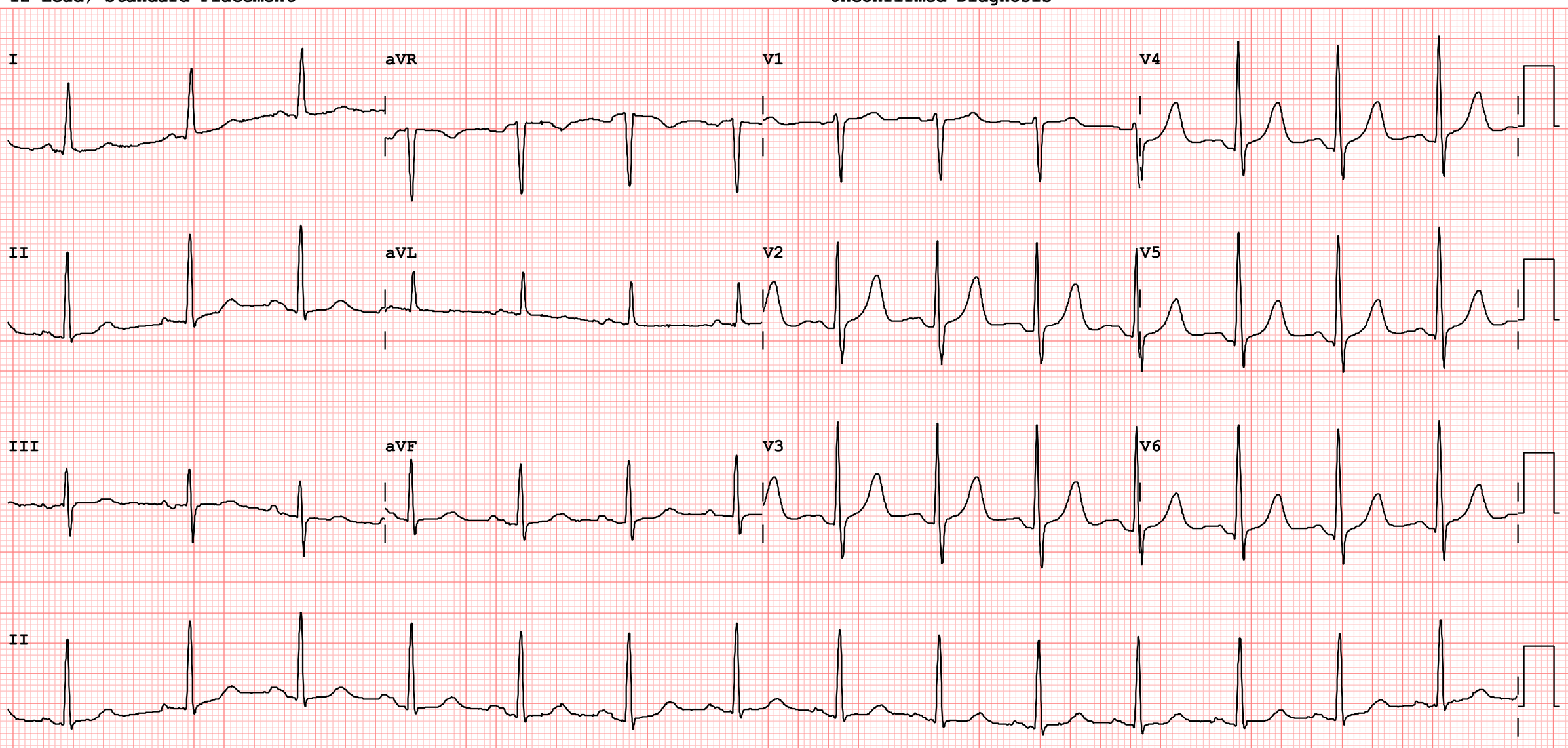
PAKA KUMARASWAMY 13/10/2021 10:35:35

69 Years Male SRINIVASA HEART CENTRE,HNK,WGL.

Rate	86	. SINUS RHYTHM	normal P axis, V-rate 50- 99
RR	698	. ABNORMAL R-WAVE PROGRESSION, EARLY TRANSITION	QRS area>0 in V2
PR	170	. BORDERLINE ST ELEVATION, ANTEROLATERAL LEADS	ST >0.06mV, I aVL V2-V6
QRSD	92		
QT	397		
QTcB	475		
QTcF	448		
--AXIS--			
P	21		
QRS	34		
T	60		

- BORDERLINE ECG -

12 Lead; Standard Placement Unconfirmed Diagnosis



Device: Speed: 25 mm/sec Limb: 10 mm/mV Chest: 10.0 mm/mV F 60~ 0.15-150 Hz 100B CL P?